Our Skeletal System



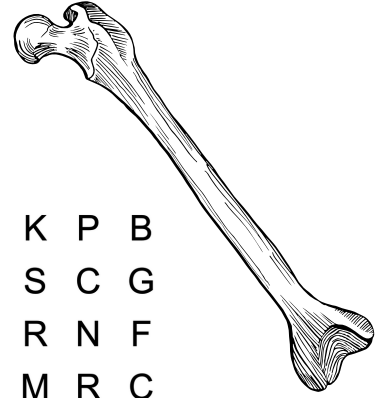

X E H Y M L I G A M Y Q T S D V F J K P B
 C R A N I S A Z D W L J C R X L V I S C G
 I H K W R Q C V M Z P T A L G N U B R N F
 P E L V I S O E G R Q D R W V E R T M R C
 V B S M B F L S T F Y P T K C Z N H K D L
 T G J P C B H U M E R J I O X H F U A Q N
 L H I Z A Y M L P S F R L N M Z O E G U J
 B O N K G T A C V L X N A S T W Y R M D I
 D X F P E J B H E W Q I G B V C J D T U C
 G R J O I N K O F R B U E N Q L S M S N R
 C D P Y W X E B T G A M J H U M E R U S D
 R I K B Z P H F O L J N S T X G D L K O T
 U V R H S K C R A N I U M Z B L I G A R Q
 Y E M C A G F N H B E V P D I F W C L P J
 M R V B F S J A C L H S F C X J S E M K Z
 P T U V A R T I L A T Q G A R O B N X T M
 Q E K I W Y O H N Z W D Y L J I R P C G K
 R B M L I G A M E N T S R H Y N S A B N O
 S R D K F V L T D G I Q J F C T G N U L Z
 T A P B M W I B C A G P H J E S X G K S T
 L E H I J E V Y F Q A F E M U W O B H J C



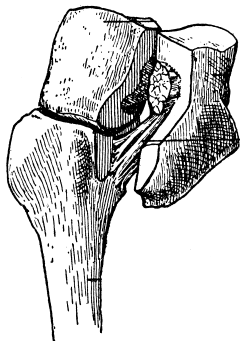

bones
 cranium
 rib cage
 joints
 femur

cartilage
 vertebrae
 pelvis
 ligaments
 humerus

